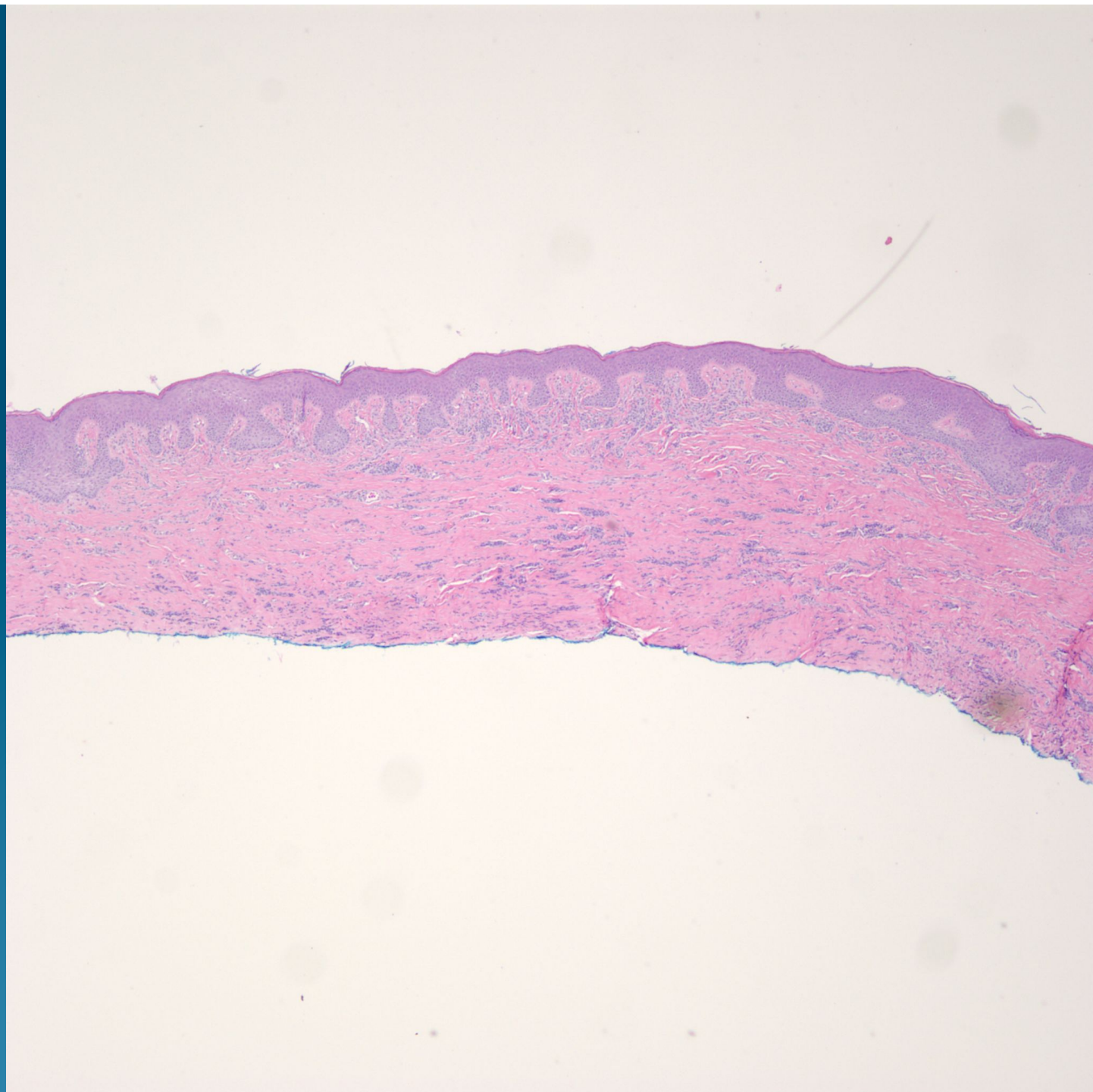
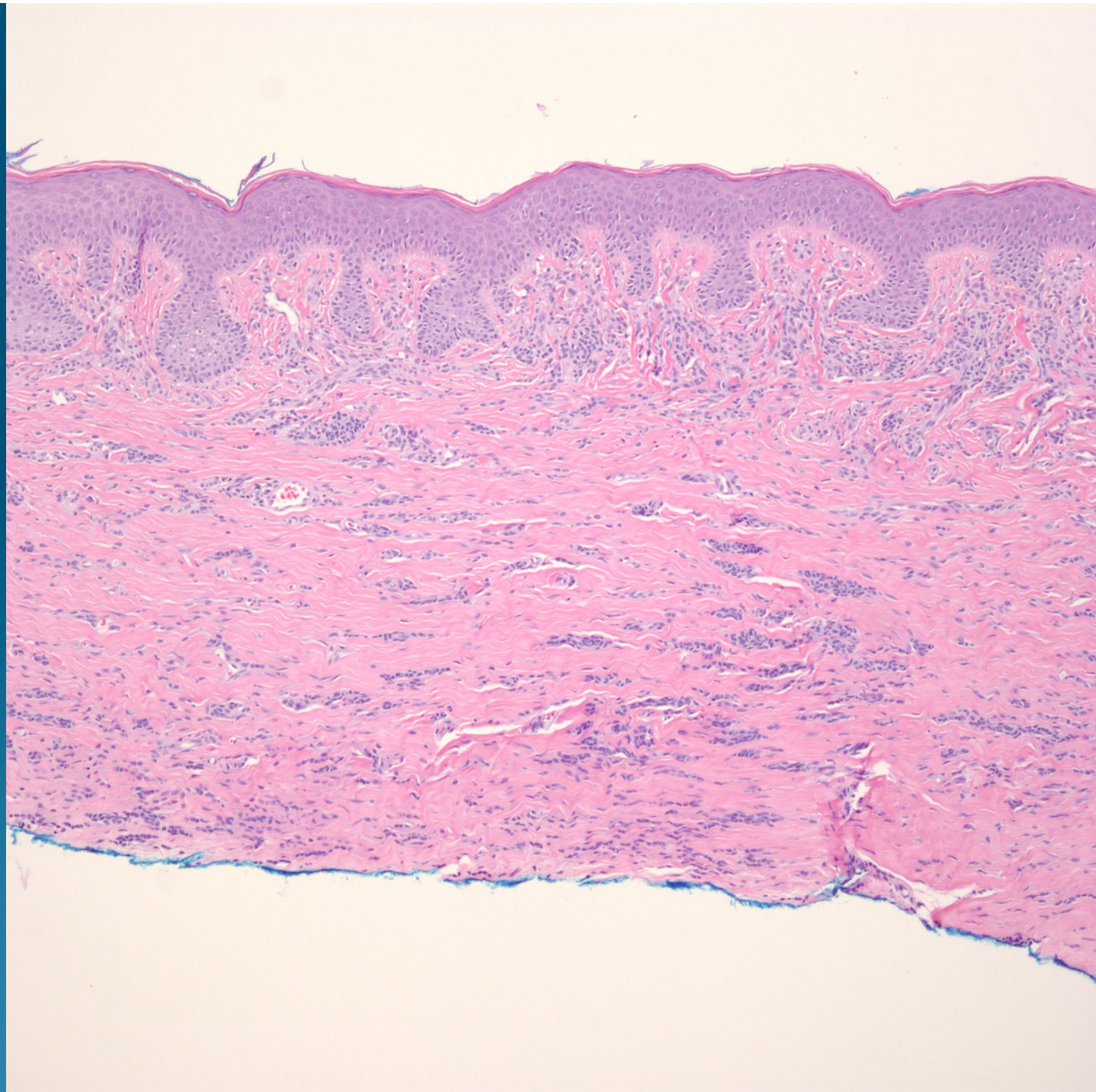
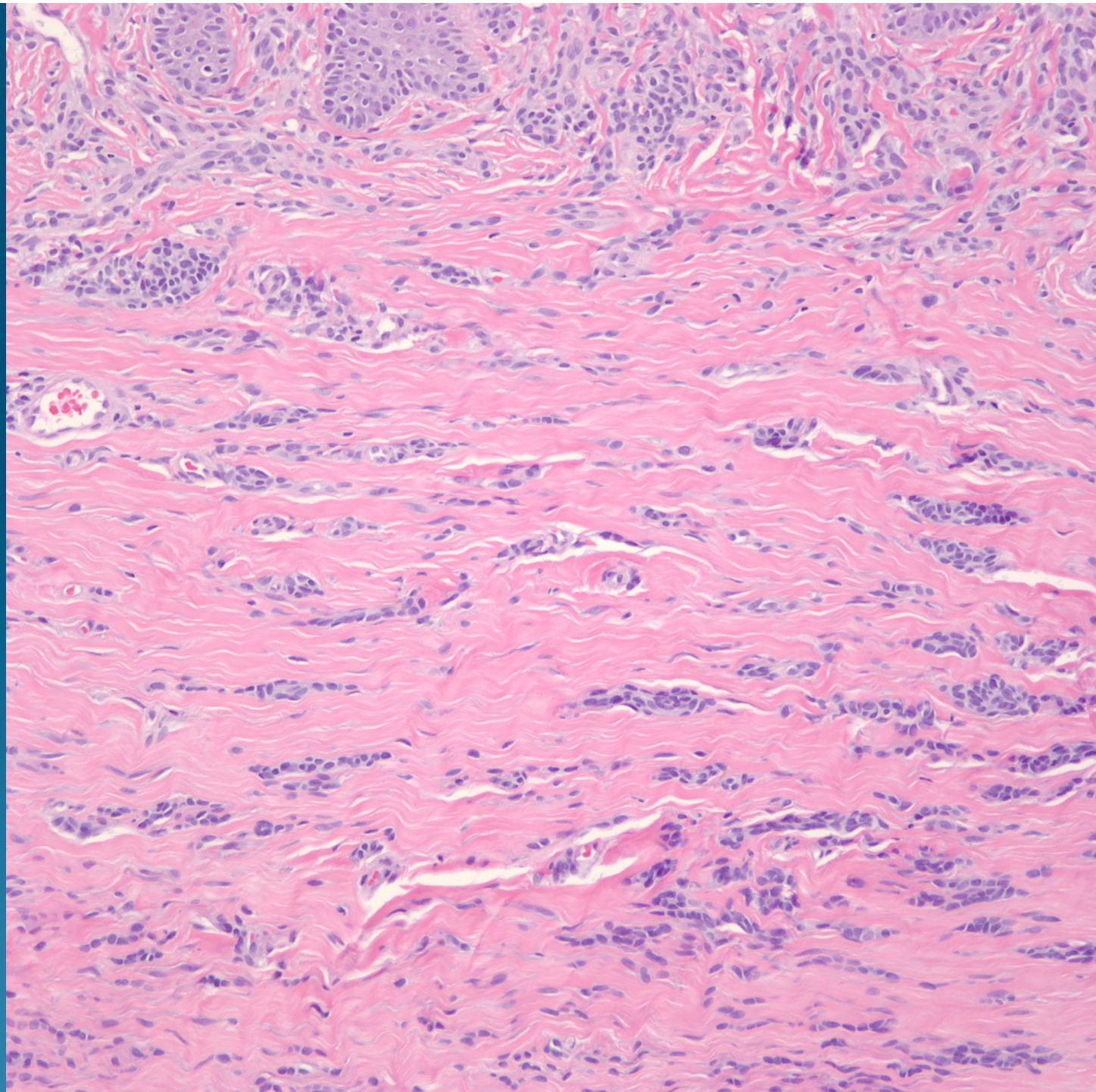
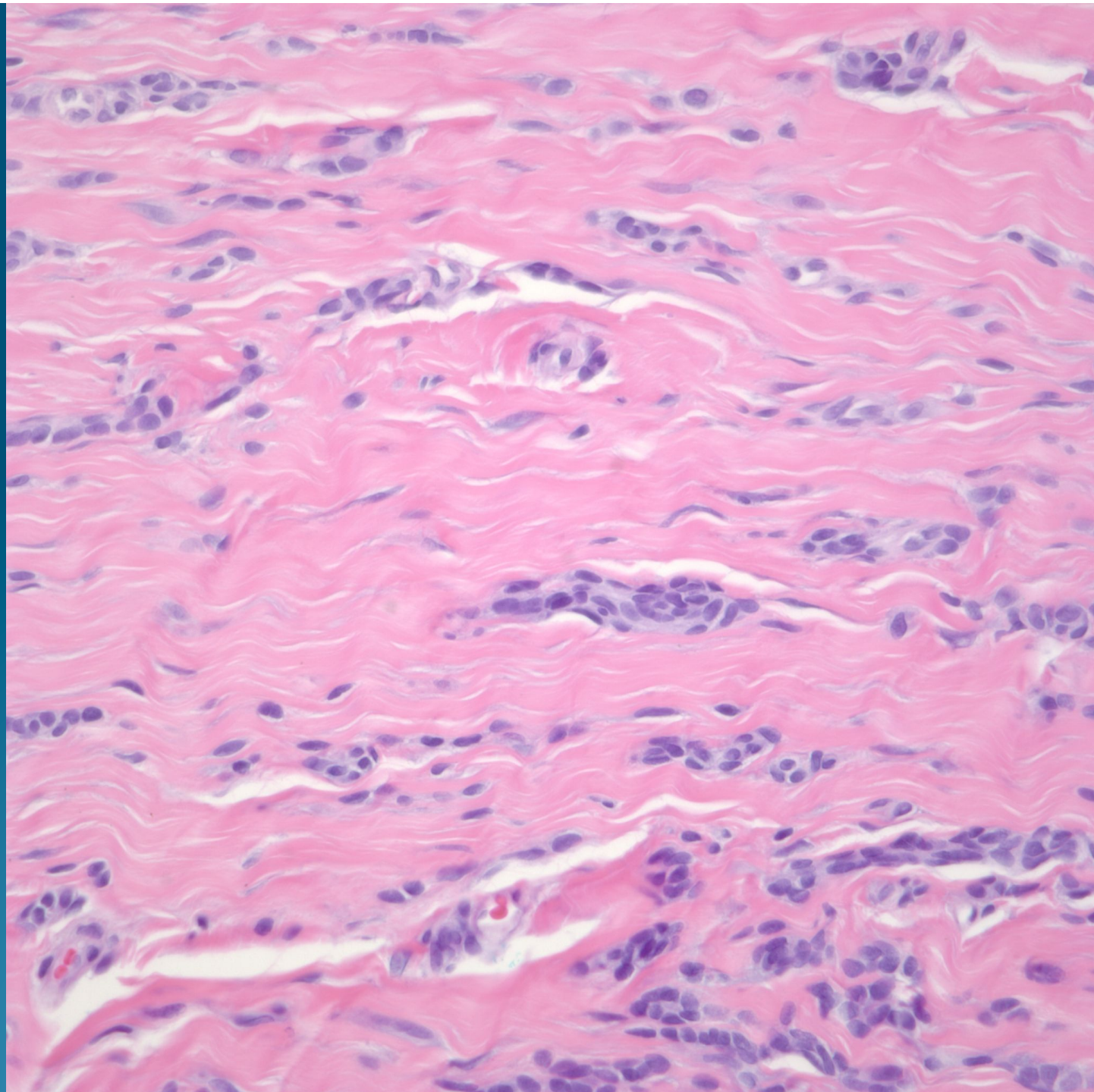


Melan A



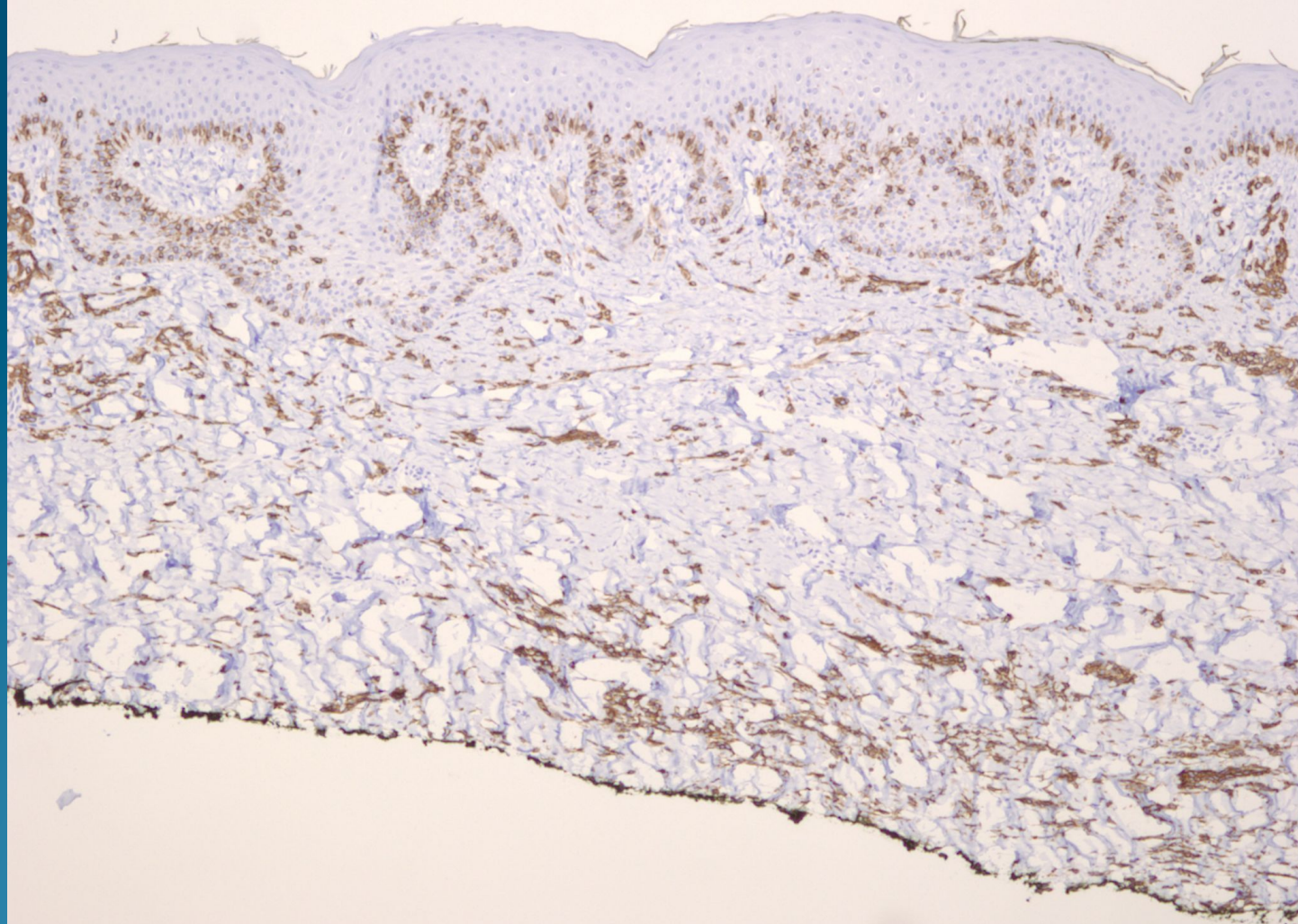

Compound nevus with extensive
dermal sclerosis

Cytologi-
Cally
Bland
Melano-
cytes



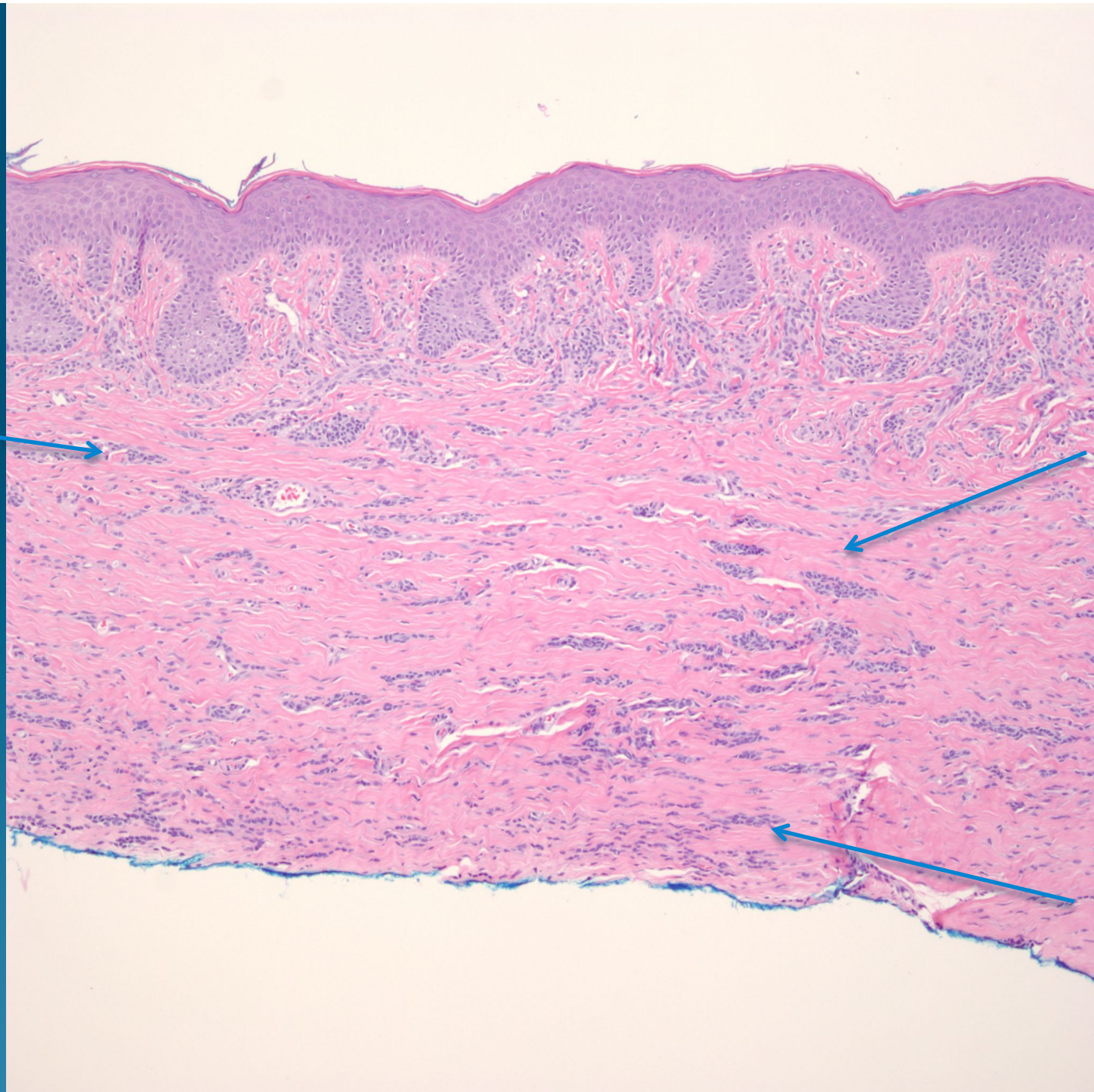

Extensive
sclerosis

Matura-
Tion
of mela-
nocytes